Introducing the right coronary artery

Introducing three main views for RCA interrogation

Left anterior oblique (LAO) 40°



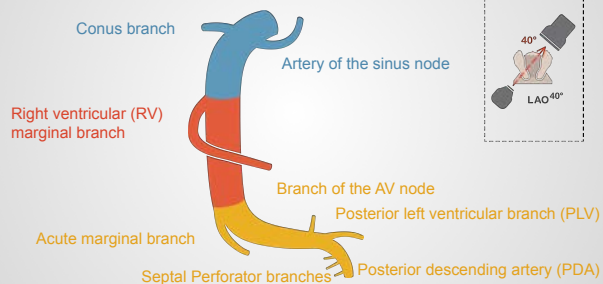

Left anterior oblique (LAO) 40°, Cranial 25°



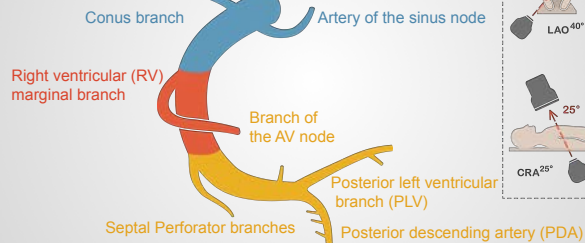

Right anterior oblique (RAO) 30°



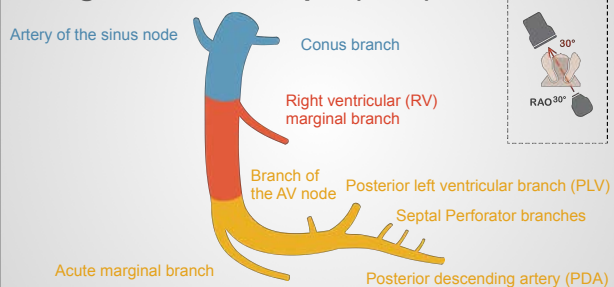

LAD collaterals in RCA RAO view